# What is the best diagnosis?

- A. Psoriasis vulgaris
- B. Pityriasis rubra pilaris
- C. Lichen striatus
- D. Acrodermatitis enteropathica
- E. Seborrheic dermatitis

*Psoriasis vulgaris*

# Pearls



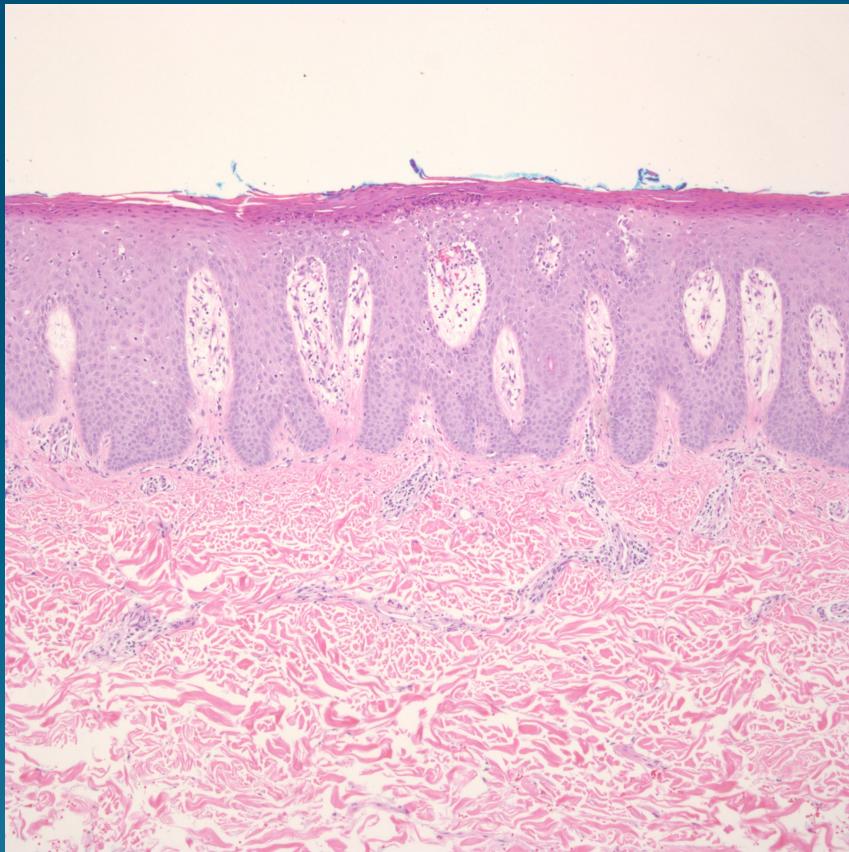

- Regular psoriasiform elongation of the rete ridges
- Thinning of the suprapapillary plates
- Intracorneal and subcorneal pustules
- Hypogranulosis
- Papillary dermal capillary tortuosity